星期	日期	時間	活動	Case of the week
一	12/19	08:30-09:00	※ 小科會 (住院醫師辦公室)【Rs/VS楊朝鈞】	This is a 73y/o male with underlying disease of LUL adenocarcinoma, cT2aN0M0, s/p single port VATS + trisegmentectomy + mediastinal lymph nodes dissection on 2021/10/16. This time, he came for a 2x2 cm indurated nodule with protruding stalk on right forearm for months.
二	12/20	08:00-09:00	※ 臨床病例討論會: 1. Management and treatment of actinic reticuloid 2. A case of psoriasis co-existence with bullous pemphigoid (3F門診討論室)【全科人員】 R1曾怡倫/CR陳萱 R1曾怡倫/VS楊朝鈞	
			※ 出院病例討論會 R1賴奕慈 (3F門診討論室) 【全科人員】	
		08:10-09:00	※ 住診教學 VS 朱家葆 (11B討論室)【Clerks, PGYs, Rs】	
三	12/21	13:00-15:00	※ 臨床病理討論會 (括弧內為討論重點) 1. Skin, neck ; excision : Warty dyskeratoma.(Clinicopathology of warty dyskeratoma) 2. Skin, breast, left, excision: Langerhan cell histiocytosis.(Clinicopathology of langerhan cell histiocytosis) 3. Skin, dorsal wrist, left; biopsy: Neutrophilic dermatitis with subcutaneous involvement, compatible with Sweet syndrome.(Clinicopathology of subcutaneous sweet's syndrome) 4. Skin, ankle, right; biopsy: Squamous cell carcinoma, well differentiated.(Clinicopathology of Marjolin ulcer) 5. Skin, neck, right; biopsy: Mild spongiotic psoriasiform dermatitis with parakeratosis. (Clinicopathology of pityriasis rubra pilaris) 6. Skin, leg, left, biopsy: Consistent with leukocytoclastic vasculitis. (Clinicopathology of mycoplasma induced leukocytoclastic vasculitis)	
				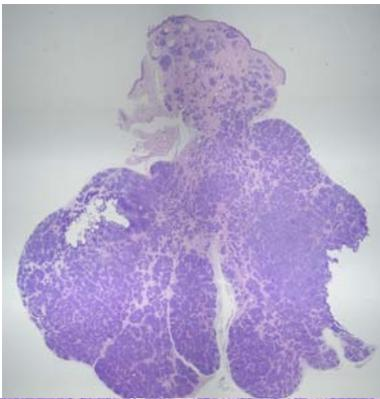 <div style="display: flex; flex-direction: column; align-items: center;"> <div style="border: 1px solid black; padding: 2px;">VS劉威廷</div> <div style="border: 1px solid black; padding: 2px;">VS許釗凱</div> <div style="border: 1px solid black; padding: 2px;">VS李兆甯</div> <div style="border: 1px solid black; padding: 2px;">VS許釗凱</div> <div style="border: 1px solid black; padding: 2px;">VS趙曉秋</div> <div style="border: 1px solid black; padding: 2px;">VS何英右</div> </div>
		15:00-16:00	※ 廠商演講 585 黃雷射 儀器介紹及臨床分享 沃醫學股份有限公司 (3F門診討論室)【全科人員】	
		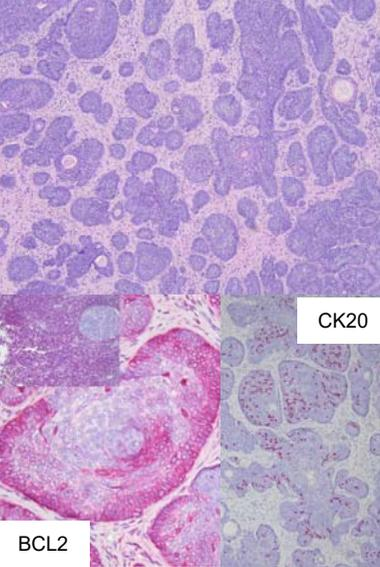 17:30-18:00	※ 科會 (3F門診討論室)【全科人員】	
		08:00-09:00	※ 外訓醫師 seminar Overview of uremic pruritus 慈濟家醫科 R郭力元/VS朱家葆(3F門診討論室&視訊會議)【全科人員】	
五	12/23	08:00-09:00	※ 住院醫師讀書會 Fitzpatrick 9e. Ch 162 R4 葉芮苙 (3F門診討論室)【Rs】	
六	12/24		※ 值班主治醫師查房	
日	12/25			※ Answer for the last week's case: intravascular myopericytoma