星期	日期	時間	活動	Case of the week
一	04/18	  金榜題名 賀 羽安 & 威廷 & 琇真 醫師 高分通過專科考試!		62 y/o male with folliculotropic mycosis fungoides, patch and plaque type, face (left postauricular area, left side of forehead, and left submandibular area), trunk, and four extremities, with folliculotropic mycosis fungoides, scalp, diagnosed in 2020/10 This time, for 6 months Some thin erythematous flat-topped papules and plaques on the scalp.
二	04/19	08:00-09:00	※ PGY seminar Compare the treatment effect of UVB, excimer and UVB with minipulse therapy for vitiligo Tapering and discontinuation of biologics in patients with psoriatic arthritis	
三	04/20	08:00-09:00	※ 住診教學 VS 李兆甯 (11B討論室) 【Clerks, PGYs, Rs】	VS 杜威廷 VS 廖怡貞 VS 楊省三 VS 朱家葆 VS 杜威廷 VS 趙曉秋
		13:00-15:00	※ 臨床病理討論會 (括弧內為討論重點) 1. Nail, nail bed labeled (1), thumb, right, excision: Epidermal hyperplasia of nail bed. . (Clinicopathology review of onychopapilloma) 2.. Skin, left ear helix, biopsy: Ulcer with crust.(Clinicopathology review of chondrodermatitis nodularis helicis) 3. Skin, left calf, biopsy: Compatible with elephantiasis verrucosa nostra. (Clinicopathology review of elephantiasis verrucosa nostra) 4. Skin, right iliac area, excision: Hidradenoma.(Clinicopathology review of nodulocystic hidradenoma) 5.. Skin, left leg, biopsy: Atrophic lichen planus (Clinicopathology review of atrophic lichen planus) 6.. Skin, left leg, biopsy: Acroangiokeratosis (Clinicopathology review of acroangiokeratosis)	
		15:30-16:30	※ 廠商演講: What is so different about Enstilar? VS 李兆甯 (3F門診討論室) 【全科人員】	
四	04/21	08:00-09:00	※ 美容醫學課程 林宏謙醫師 【Rs】	  
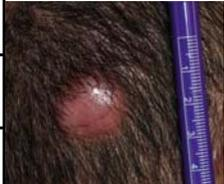

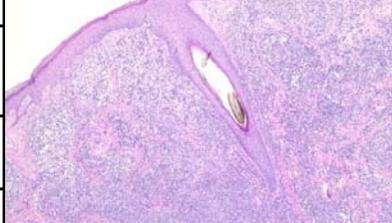

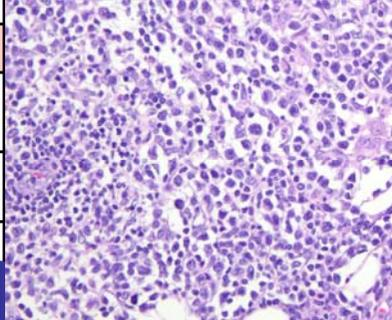

五	04/22	08:00-09:00	※ 住院醫師讀書會: Fitzpatrick 9e Ch. 118 & 120 R1瀚棠 / R1芮苒 (3F門診討論室) 【Rs】	
六	04/23		※ 值班主治醫師查房	
日	04/24		※ Answer for the last week's case: Myeloid sarcoma..	