星期	日期	時間	活動	Case of the week
一	04/11	08:30-09:00	※ 小科會 (3F門診討論室) 【Rs, VS 楊朝鈞】	A 55 y/o male with HCC s/p lobectomy and peretinoin, Myelodysplastic syndrome, s/p Vidaza x 7 (2017/08~2018/01), s/p allogenic hsSCT with GVHD. This time, there was 2 purpurish plaques on abdomen for 2 weeks.
二	04/12		※ 研究討論會: Review of Phaeohyphomycosis infection - Curvularia Overview of laser devices in dermatology department of NCKUH VS 廖怡貞 R陳萱/VS趙曉秋	
三	04/13	08:00-09:00 13:00-15:00	※ 住診教學 VS 李兆甯 (11B討論室) 【Clerks, PGYs, Rs】 ※ 臨床病理討論會 (括弧內為討論重點) 1. Skin, nape, right; excision: Keloidal dermatofibroma. (Clinicopathology review of keloidal dermatofibroma) 2.. Skin, submandibular region, left; biopsy:Subepidermal vesicular dermatitis (Special case of recurrent facial blistering disease) 3. Skin, forehead; biopsy: Compatible with peripheral T-cell lymphoma involvement. (Clinicopathology review of peripheral T-cell lymphoma) 4. Skin, forearm, left; biopsy:Dermatomyositis (Clinicopathology review of juvenile dermatomyositis) 5.. Lip, lower, right; excision:Vacuolar interface dermatitis (Utility of CD123 in helping diagnosis of lupus erythematosus) 6.. Skin, scalp, right, excision: Mycosis fungoides with large cell transformation. (Clinicopathology review of mycosis fungoides(MF) with large cell transformation) R2 林謙 / VS 李玉雲 (3F門診討論室) 【全科人員】	VS 趙曉秋 VS 許釗凱 VS 楊朝鈞 VS 楊朝鈞 VS 王德華 VS 趙曉秋
四	04/14	08:00-09:00 17:00-18:00	※外訓醫師報告 Smoking and skin diseases 成大家醫科R王耀增/VS朱家葆(3F門診討論室) 【全科人員】 ※ 期刊討論會 Early onset female pattern hair loss: A case-control study for analyzing clinical features and genetic variants(J Dermatol Sci. 2022 Feb 28;S0923-1811(22)00060-3.) R3 陳麒亘 / VS 楊朝鈞 Fibrosing alopecia in a pattern distribution (J Am Acad Dermatol 2021;85:1557-64)R2 黃信奮 / VS 楊朝鈞 ※ 科會 (視訊會議) 【總醫師及主治醫師】	MPO stain →    

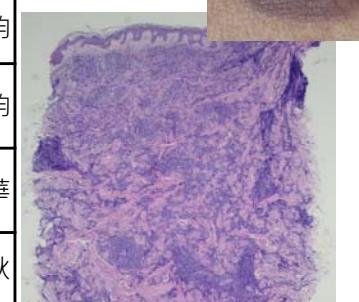

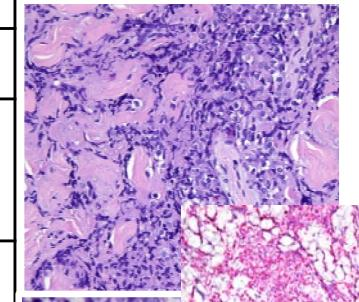

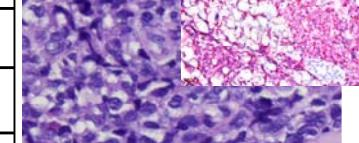

五	04/15	08:00-09:00	※ 住院醫師讀書會: Fitzpatrick 9e Ch. 116 R3 陳麒亘 / R3 陳萱 (3F門診討論室) 【Rs】	
六	04/16		※ 值班主治醫師查房	
日	04/17		※ Answer for the last week's case: nodular amyloidosis.	